Toward a functional definition of ankyloglossia: validating current grading scales for lingual frenulum length and tongue mobility in 1052 subjects

Audrey Yoon, Soroush Zaghi, Rachel Weitzman, Sandy Ha, Clarice S. Law, Christian Guilleminault & Stanley

Y.C. Liu

Sleep and Breathing

International Journal of the Science and Practice of Sleep Medicine

ISSN 1520-9512

Sleep Breath DOI 10.1007/s11325-016-1452-7





Your article is protected by copyright and all rights are held exclusively by Springer-Verlag Berlin Heidelberg. This e-offprint is for personal use only and shall not be selfarchived in electronic repositories. If you wish to self-archive your article, please use the accepted manuscript version for posting on your own website. You may further deposit the accepted manuscript version in any repository, provided it is only made publicly available 12 months after official publication or later and provided acknowledgement is given to the original source of publication and a link is inserted to the published article on Springer's website. The link must be accompanied by the following text: "The final publication is available at link.springer.com".



EPIDEMIOLOGY • ORIGINAL ARTICLE



Toward a functional definition of ankyloglossia: validating current grading scales for lingual frenulum length and tongue mobility in 1052 subjects

Audrey Yoon ¹ • Soroush Zaghi ^{2,3} • Rachel Weitzman ⁴ • Sandy Ha ⁵ • Clarice S. Law ¹ • Christian Guilleminault ⁶ • Stanley Y.C. Liu ²

Received: 18 October 2016 / Revised: 25 November 2016 / Accepted: 28 December 2016 © Springer-Verlag Berlin Heidelberg 2017

Abstract

Purpose Alterations of the lingual frenulum may contribute to oromyofacial dysfunction, speech and swallowing impediments, underdevelopment of the maxillofacial skeleton, and even predispose to sleep breathing disorder. This study aims to assess the utility of existing instruments for evaluation of restricted tongue mobility, describe normal and abnormal ranges of tongue mobility, and provide evidence in support of a reliable and efficient measure of tongue mobility.

Methods A prospective cohort study of 1052 consecutive patients was evaluated during a 3-month period. Age, gender, ethnicity, height, weight, BMI, maximal interincisal mouth opening (MIO), mouth opening with tongue tip to maxillary incisive papillae at roof of mouth (MOTTIP), Kotlow's freetongue measurement, and presence of severe tongue-tie were recorded. Secondary outcome measures include tongue range of motion deficit (TRMD, difference between MIO and MOTTIP) and tongue range of motion ratio (TRMR, ratio of MOTTIP to MIO).

- Audrey Yoon jungdds@gmail.com
- Sections of Pediatric Dentistry and Orthodontic, Division of Growth and Development, UCLA School of Dentistry, 10833 Le Conte Ave, Los Angeles, CA 90095, USA
- Division of Sleep Surgery, Department of Otolaryngology—Head and Neck Surgery School of Medicine, Stanford University, Stanford, CA 94305, USA
- ³ UCLA Health, Santa Monica, CA 90404, USA

Published online: 17 January 2017

- ⁴ Harvard Medical School, Boston, MA 02115, USA
- UCLA School of Dentistry, Los Angeles, CA 90095, USA
- Stanford Outpatient Medical Center, Stanford University Sleep Medicine Division, Redwood City, CA 94063, USA

Results Results indicate that MIO is dependent on age and height; MOTTIP and TRMD are dependent on MIO; Kotlow's free-tongue measurement is an independent measure of free-tongue length and tongue mobility. TRMR is the only independent measurement of tongue mobility that is directly associated with restrictions in tongue function.

Conclusions We propose the use of tongue range of motion ratio as an initial screening tool to assess for restrictions in tongue mobility. "Functional" ankyloglossia can thus be defined and treatment effects followed objectively by using the proposed grading scale: grade 1: tongue range of motion ratio is >80%, grade 2 50–80%, grade 3 < 50%, grade 4 < 25%.

Keywords Ankyloglossia · Frenulum · Tongue tie · Oromyofacial dysfunction · Classification of ankyloglossia · Tongue tie grading scale

Introduction

The tongue is a dynamic organ that impacts breathing, speech, breastfeeding, and swallowing and thereby plays a critical role in facial development. In utero, the forward growth of the tongue is guided by the lingual frenulum, a thin strip of tissue that attaches the floor of the mouth to the ventral surface of the tongue [1]. During fetal development, the lingual frenulum functions to create a balance between the tongue, lip muscles, and growing facial bones. After birth, as the tongue muscles lengthen, the lingual frenulum retracts and becomes thin [2]. In some cases, the lingual frenulum fails to recede, tethering the tongue to the floor of the mouth. This results in ankyloglossia, commonly described as "tongue tie," a congenital oral anomaly that is characterized by an abnormally short or altered attachment of the lingual frenulum restricting tongue mobility to varying degrees [3].



Ankyloglossia that functionally limits tongue mobility has tremendous clinical significance. It causes breastfeeding difficulties during infancy, including early weaning, diminished sucking and swallowing functions, and poor weight gain [4]. Ankyloglossia also affects upper and lower jaw development, periodontal tissue maturation, and dental occlusion. In a typically developing child, a balance exists between the lingual and the buccal musculature: the tongue pushes against the dentition and jaw in an expansile fashion, while the buccal musculature counters this force vector. With ankyloglossia, the tethering of the tongue to the floor of the mouth restricts adequate lingual force to expand the dentition and jaws. This leads to altered position and morphology of the jawbone [5]. Specifically, it has been shown that ankyloglossia contributes to maxillary hypoplasia (underdevelopment of the upper jaw bones), which then can predispose toward speech difficulty, nasal obstruction [6], mouth breathing [7], and obstructive sleep apnea [8].

It is important to identify patients with ankyloglossia at an early age, especially during facial development. When there are obvious nursing or speech difficulties in infants or young children, physicians more readily identify a severe lingual frenulum anomaly and direct patients to treatment [9]. However, differentiating the anatomical variations of the altered frenulum and the potential impact of mild to moderate restricted tongue mobility may be more challenging. Various methods to assess the degree of ankyloglossia and limitations in tongue mobility have been described [2, 4, 10–13]. Martinelli et al. have developed a comprehensive validated protocol for assessment of the lingual frenulum in infants that includes clinical history, anatomo-functional, and nutritive and non-nutritive suction evaluations [4, 14]. Similarly, Marchesan et al. have developed a similar protocol for assessment of the lingual frenulum in children and adults that includes clinical history, tongue mobility, anatomical shape, functional assessments, resting tongue position, and speech evaluations [10, 11]. These tools, however, require a timeintensive 30- to 60-min evaluation by a qualified and appropriately trained practitioner to administer. The objective of this study is to (1) validate the existing instruments for measurement of restricted tongue mobility in >1000 consecutive pediatric (6 years and older) and adult patients, (2) describe normal and abnormal ranges of restricted tongue mobility, and (3) propose a simple grading scale for the functional assessment of tongue mobility that is efficient for clinical use as a screening tool applicable in children and adults.

Methods

Study design

This is a prospective cohort study of 1052 consecutive patients evaluated in a private orthodontic office (AY) during the 3-



Data Collection method

The following data were prospectively and consecutively collected on all subjects who presented for orthodontic evaluation and provided written consent: age, gender, ethnicity (White, Hispanic, Asian, Indian, Black, Other), height (cm), weight (kg), BMI (kg/m²), maximal interincisal mouth opening (MIO, mm), interincisal mouth opening with tongue tip to maxillary incisive papillae at roof of mouth (MOTTIP, mm), Kotlow's free-tongue measurement (length from base of tongue insertion of the lingual frenulum to the tip), and presence of severe clinically apparent ankyloglossia using Kotlow's structural guidelines. The quick-tongue tie assessment tool was used for measurements of MIO and MOTTIP, as well as Kotlow's free-tongue measurement (see Fig. 1).

All measurements were obtained with the patient in natural head position, which is a standardized and reproducible position of the head in an upright posture with the eyes focused on a point in the distance at eye level [16]. Natural head position implies that the visual axis is horizontal. For MIO measurement, patients were instructed to "open your mouth." The measurement was obtained on the first mouth opening to avoid jaw protrusion or excessive translation at the temporomandibular joint. Patients were not encouraged to open their mouth "as widely as possible." For MOTTIP measurement, patients were instructed to "touch the tongue to the back of the front two teeth and open your mouth." This measurement is obtained with the tongue at the incisive papillae and not at the incisive foramen which is used as "the spot" landmark during training with myofunctional therapy [17]. Kotlow's freetongue measurement was obtained as previously reported [12] by measuring the length of the ventral surface of the tongue (while in full extension) from the insertion of the lingual frenulum to the tongue tip. The presence of severe clinically apparent tongue tie was assessed using Ruffoli's classification of levels of ankyloglossia and measurement



Fig. 1 Examples of tongue functioning and length measurements using the Quick Tongue Tie Assessment Tool (QTT): mouth opening with tongue tip to incisive papilla (MOTTIP), maximal interincisal mouth opening (MIO), and Kotlow's free-tongue measurement. Tongue range of motion deficit (TRMD) is defined as the difference between MIO and MOTTIP. Tongue range of motion ratio (TRMR) is defined as the ratio of MOTTIP to MIO

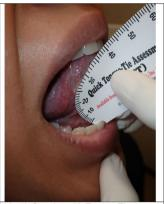

Mouth Opening with Tongue Tip to Incisive Papilla (MOTTIP, Example: 38 mm)

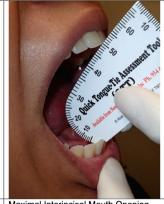

Maximal Interincisal Mouth Opening (MIO, Example: 50 mm)

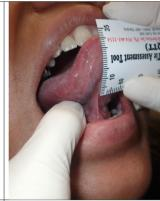

Kotlow's Free Tongue Measurement (Kotlow, Example: 31 mm)

techniques A. The length of the frenulum was measured by recording the distance between the insertion of the lingual frenulum into oral floor and the tongue. If the length of frenulum was less than 7 mm, it was classified as "severe" in level of ankyloglossia [18].

Outcome measures

Primary outcome measures include MIO, MOTTIP, Kotlow's free-tongue measurement, and presence of severe clinically apparent tongue tie. Secondary outcome measures include tongue range of motion deficit (TRMD) calculated as the difference between the MIO and MOTTIP and tongue range of motion ratio (TRMR) calculated as the MOTTIP divided by MIO.

Statistical analysis

Statistical analyses were performed using JMP Pro 12 (SAS Institute Inc., Cary, NC). Continuous variables are summarized as mean (M) \pm standard deviation (SD). Categorical variables are summarized as frequencies and percentages. Univariate analysis with Pearson's Chi square or independent t test (continuous variables) was performed to assess for nominal or continuous covariates of tongue measurements including age, gender, height, weight, BMI, and ethnicity. Bonferroni correction was applied to the interpretation of statistical significance due to the testing of multiple variables for each outcome, such that a two-tailed p value <0.0014 was required to achieve statistical significance.

Results

Our study included 1052 subjects with age ranging from 6 to 70 years. Demographic factors include age 20.1 ± 10.3 years (M \pm SD); gender 61.7% female; height 162.5 ± 12.5 cm; weight 59.9 ± 17.8 kg; and BMI 22.4 ± 5.8 kg/m².

Ethnicities include Hispanic 49.1%, Asian 25.8%, white 14.9%, non-Hispanic black 9.8%, and Indian 0.2%. This population includes 140 children (ages 6–11), 436 adolescents (age 12–17), 385 young adults (age 18–35), 84 adults (age 36–64), and 7 seniors (age > 65).

There were 40/1052 (3.8%) patients with severe clinically apparent tongue tie: 7 children, 14 adolescents, 10 young adults, and 9 adults. Measurements of tongue function of all patients are as follows (M ± SD): MIO 52.5 ± 5.4 mm, MOTTIP 33.6 ± 6.9 mm, Kotlow's freetongue measurement 17.5 ± 5.5 mm, TRMD 18.0 ± 7.7 mm, and TRMR $64 \pm 13\%$. The distribution of these measurements, including minimum, bottom 10% quantile, median, top 90% quantile, and maximum values for each age cohort are displayed in Fig. 2. Quantile box plots for each age cohort are displayed in Fig. 3. Visual assessment of the histograms for measurements of the overall population as shown in Fig. 2 demonstrates (1) MIO—multiple peaks, data symmetrical; (2) MOTTIPmultiple peaks, data skewed left; (3) Kotlow's measurement-single peak, data skewed right; (4) TRMD-multiple peaks, data skewed left; (5) TRMR—single peak, data skewed left, closely fits, and well modeled by the Johnson's S_U -distribution (a transformation of the normal distribution).

When compared to subjects without severe clinically apparent ankyloglossia, 40/1052 patients with severe clinical apparent ankyloglossia showed statistically significant differences in MOTTIP (22.2 \pm 5.7 vs. 34.0 \pm 6.5, p < 0.0001), Kotlow's measurement (12.0 \pm 3.8 vs. 17.1 \pm 3.8, p < 0.0001), TRMD (31.5 \pm 7.2 vs. 18.4 \pm 7.3, p < 0.0001), and TRMR (0.42 \pm 0.10 vs. 0.65 \pm 0.12, p < 0.0001).

Multivariate analysis with Standard Least Squares model shows age and height to be significant covariates of MIO (age: beta -0.08 ± 0.02 , p < 0.001 and height: beta 0.14 ± 0.03 , p < 0.001); the effect of these variables was strongest among children and adolescents under 18 years of age (age: beta 0.59 ± 0.08 , p < 0.001 and height: beta 0.19 ± 0.02 ,



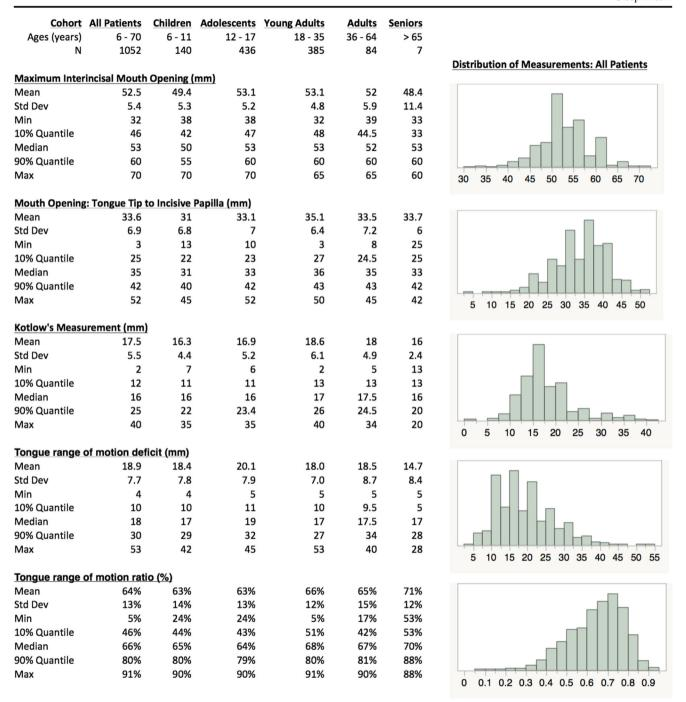

Fig. 2 Distribution of mouth opening, tongue measurements, tongue range of motion deficit, and tongue range of motion ratio by age cohort and overall population

p < 0.001). See Fig. 4a, b. Age was also a statistically significant covariate of TRMD (beta -0.09 ± 0.03 , p = 0.0012). Kotlow's free-tongue measurement, MOTTIP, and TRMR were independent of age, gender, ethnicity, height, weight, and BMI. Kotlow's free-tongue measurement and TRMR were independent of MIO, whereas MOTTIP and TRMD had significant linear correlation with the MIO variable (R^2 0.05 and 0.25, respectively, p < 0.0001). Kotlow's free-tongue measurement and TRMR correlated with each other more

strongly among patients with severe ankyloglossia (R^2 0.485) than those without severe ankyloglossia (R^2 0.314, p < 0.001). See Fig. 5.

Discussion

Tongue position and mobility play significant roles in facial skeletal development. Patients with aberrant development of



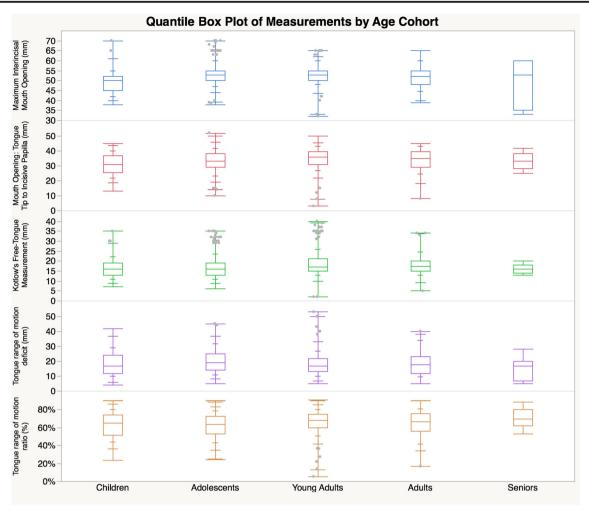

Fig. 3 Quantile box plot of measurements by age cohort: MIO, MOTTIP, Kotlow's free-tongue measurement, TRMD, and TRMR. Children 6–11 years; adolescents 12–17 years; young adults 18–35 years; adults 36–64 years; seniors >65 years

the upper or lower jaws are at increased risk of malocclusion [19], temporomandibular disorders [20], nasal obstruction [7], and obstructive sleep apnea [21]. Most recently, there have been concerted research efforts to explore the role of ankyloglossia and restricted tongue mobility as correctable risk factors of nasal obstruction and sleep-disordered breathing [17, 21, 22].

While the lingual frenulum and tongue mobility have come to the attention of the sleep medicine academic community, there is presently limited published data to guide the differentiation between normal and abnormal ranges of tongue mobility [10, 12, 18]. Here, we built upon the existing tools for assessment of tongue mobility by describing normal and abnormal parameters of tongue function among >1000 consecutive pediatric and adult subjects and provide evidence of a reliable measure of tongue mobility that is quick to use for all clinicians.

Kotlow et al. recognized the need for a classification system of ankyloglossia (tongue tie) over 15 years ago and proposed the free-tongue measurement to identify abnormal lingual frenulum attachments in the pediatric population [12]: 322 children with ages 18 months to 14 years were evaluated, where Boley gauge was used to measure the distance from the tip of the tongue to the insertion of the lingual frenulum. The study proposed that the normal length would be greater than 16 mm. Ankyloglossia was classified as Class I (mild, 12 to 16 mm), Class II (moderate, 8 to 11 mm), Class III (severe, 3 to 7 mm), and Class IV (complete ankyloglossia). A weakness with this method is that the tongue is especially flexible in young children and is difficult to control and stabilize during measurement [12]. To mitigate this weakness, structural guidelines were also used to assist in the determination of functional tongue limitations. Ruffoli et al. followed with a validation study in 200 children aged 6 to 12 years to describe normal and abnormal ranges of frenulum measurement (normal ≥ 20 mm, mild ankyloglossia 16–19 mm, moderate 8–15 mm, severe ≤ 7 mm) as well as MOTTIP (normal ≥ 23 mm, mild ankyloglossia 17 to 22 mm, moderate 4 to 16 mm, severe ≤ 3 mm) [18].



Fig. 4 Measurement of maximal interincisal mouth opening was found to be dependent on patient age and height. a Maximum interincisal mouth opening (mm) by age (years). The red line represents female gender, the blue line represents male gender, and the green line shows the mean diamond including the mean with 95% confidence interval of the mean for each age in years. b Maximum interincisal mouth opening (mm) by height (cm) for age <18 years

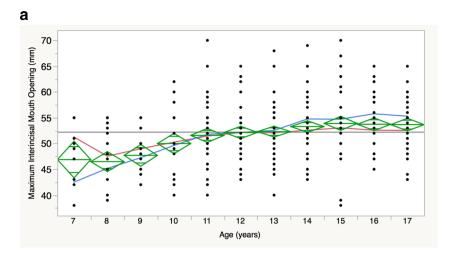

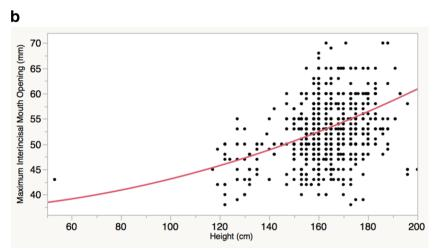

Fig. 5 Kotlow's free-tongue measurement vs. assessment of functioning with tongue range of motion ratio (TRMR). Kotlow's free-tongue measurement correlates only modestly with tongue range of motion (functioning). Kotlow's freetongue measurement <20 mm was found to have 16.1% sensitivity and 77.6% specificity as a tool to predict below average tongue functioning in this series (TRMR grades 3-4). Among 295/ 1052 (28.0%) subjects with Kotlow's free-tongue measurements in the normal range (> 20 mm), there were still found to be 66 subjects with below average tongue functioning

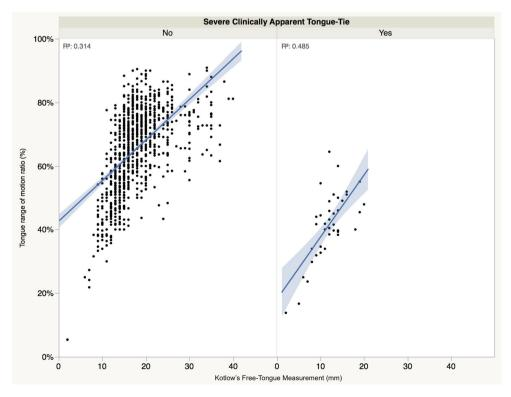



Hazelbaker et al. developed a lingual frenulum measurement for use in breast-feeding infants. The Hazelbaker Assessment Tool for Lingual Frenulum Function (HATLFF) is based on clinical observations from lactation counselors [13]. HATLFF consists of five structural and seven functional criteria that have been validated by multiple groups with moderate reliability. [23–25] However, HATLFF only applies to infants

Marchesan et al. developed a quantitative method to classify the lingual frenulum in adults for assessment of speechlanguage pathology [10]. Based on 98 adult subjects, they characterized the relationship between maximal interincisal mouth opening (MIO) to tongue tip movement toward the incisal papilla (TTIP). This is described either by (1) the difference between MIO and TTIP (TRMD) or (2) the ratio of TTIP to the MIO (TRMR). Among 16 subjects with short frenulum and 82 patients with normal frenulum, MIO was 46.6 ± 5.1 vs. 47.9 ± 6.9 mm (NS); MOTTIP was 28.1 ± 4.7 vs. 33.1 ± 5.0 (p = 0.0005); TRMD was 19.4 ± 7.7 vs. 13.4 ± 6.1 (p = 0.0056); and TRMR was 50 vs. 60%. A limitation of this study in adults was the sample size. Marchesan et al. then followed up with the same protocol to assess the lingual frenulum in more than 1400 adults [11] and infants [4] age 8 months to 62 years. [26] This allowed for the development of a comprehensive qualitative tool. [11].

To date, our study is the largest quantitative validation of Kotlow's free-tongue measurement and Marchesan's

MOTTIP, TRMD, and TRMR measurements in 1052 subjects with age ranging from 6 to 70 years. Our results indicate that (1) MIO is dependent on age and height, especially for children and adolescents under 18 years of age (consistent with prior reports [27]). Hence, the covariates age and height need to be considered when determining quantile cutoffs for MOTT and TRMD as these measurements are dependent on MIO; (2) Kotlow's freetongue measurement and Marchesan's TRMR are independent measures of free-tongue length and tongue mobility respectively and are not significantly influenced by age, gender, height, weight, ethnicity, or MIO; (3) Kotlow's free-tongue measurement has low sensitivity (16.1%) and only modest specificity (77.6%) for the diagnosis of functional ankyloglossia (tongue-tie); and (4) Marchesan's TRMR is the only independent measurement of tongue mobility that is directly associated with restrictions in tongue function.

Limitations to the study include (1) unblinded single-rater measurements based on one clinical encounter, (2) disproportionate racial ethnic groups (although this can be a strength as compared to previous studies which had more homogeneous ethnic populations), (3) cross-sectional nature of the study (where long-term longitudinal follow-up studies may be most ideal but not feasible), (4) no patients under the age of 6, and (5) analysis based on subjective "clinically significant" ankyloglossia.

Fig. 6 A grading scale for the functional classification of ankyloglossia is proposed based on the TRMR (ratio of MOTTIP to MIO) building on the classification of Ferrés-Amat et al. [28]. Grade 1: tongue range of motion ratio is >80%, grade 2 50-80%, grade 3 <50%, grade 4 <25%. Higher grades reflect decreased tongue mobility and increased severity of tongue tie. The photos here demonstrate the deficit in the mobility of the tongue tip relative to MIO. With increasing ankyloglossia, the tongue tip is unable to touch the incisive papilla unless the mouth opening is closed to some extent. Considering grade 3, mouth opening is limited to 50% of maximal opening in order for the tongue tip to reach the incisive papilla. For grade 4, mouth opening is limited to 25% of MIO for the tongue tip to reach the incisive papilla

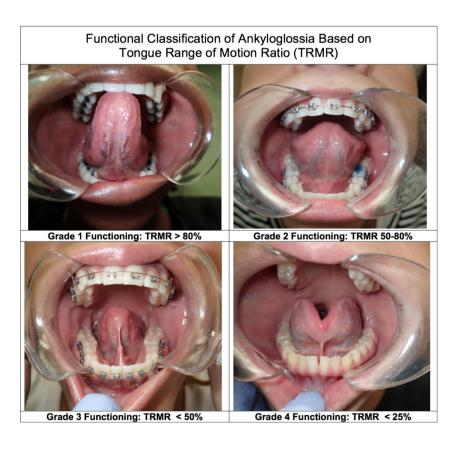



Conclusion

We propose the use of TRMR as an initial screening tool to assess for restrictions in tongue mobility, where a normal value for TRMR is between 51 and 77% (this represents the $M \pm 1$ SD to include 68% of the population). Values below 46% can be considered significantly below average (bottom 10%), and values greater than 80% represent significantly above average functioning (top 10%). A functional TRMR grading scale based on our findings is proposed in Fig. 6: grade 1 = 80%, grade 2 = 50-80%, grade 3 = 50%, grade 4 = <25%. With the high reliability and precision of TRMR in assessing tongue mobility, our proposed grading scale enables a functional definition of ankyloglossia that can be used to assess treatment effects of myofunctional therapy and frenulum surgery. The grading scale allows clinicians to effectively communicate tongue mobility and associated nasal and oral function as they pertain to facial development. Further studies are needed to characterize the specific alterations to the lingual frenulum that render functional impairments.

Acknowledgments The authors would like to thank Reuben Kim DDS PhD (UCLA School of Dentistry, Los Angeles, CA 90095) for editing of the manuscript.

Author contributions All the authors met the four criteria for authorship established by the International Committee of Medical Journal Editors: Audrey Yoon, Soroush Zaghi, and Stanley Liu were responsible for the conception, design, analysis; drafting and revising the work; and reviewing the manuscript. Rachel Weitzman and Sandy Ha had substantial contributions to the acquisition of data for the work as well as in drafting and revising the work and reviewing the manuscript. Clarice S. Law and Christian Guilleminault had substantial contributions to data analysis, interpretation of data for the work, and revising the work critically for important intellectual content. Additionally, all authors provided final approval of the version to be published and agreed to be accountable for all aspects of the work including ensuring the accuracy and/or integrity of the work.

Compliance with ethical standards

Funding The Stanford REDCap database used for this study was supported by the National Center for Research Resources and the National Center for Advancing Translational Sciences, National Institutes of Health, through grant UL1 RR025744. The content is solely the responsibility of the authors and does not necessarily represent the official views of the NIH. There was otherwise no financial or material support for this work.

Conflict of interest The authors declare that they have no conflict of interest.

References

 Schoenwolf GC BS, Brauer PR, Francis-West PH (2015) Larsen's human embryology. vol 5th ed. Churchill Livingstone

- Tsaousoglou P, Topouzelis N, Vouros I, Sculean A (2015)
 Diagnosis and treatment of ankyloglossia: a narrative review and
 a report of three cases. Quintessence international (Berlin,
 Germany: 1985) 47(6):523–534
- Srinivasan B, Chitharanjan AB (2013) Skeletal and dental characteristics in subjects with ankyloglossia. Prog Orthod 14(1):1–7
- Martinelli RLC, Marchesan IQ, Berretin-Felix G (2012) Lingual frenulum protocol with scores for infants. Int J Orofacial Myology 38:104–112
- Meenakshi S, Jagannathan N (2014) Assessment of lingual frenulum lengths in skeletal malocclusion. Journal of clinical and diagnostic research: JCDR 8(3):202
- Guilleminault C (2013) Pediatric obstructive sleep apnea and the critical role of oral-facial growth: evidences. Front Neurol 3·184
- Martins DLL, Lima LFSC, de Farias Sales VS, Demeda VF, de Oliveira ÂRS, de Oliveira FM, Lima SBF (2014) The mouth breathing syndrome: prevalence, causes, consequences and treatments. A literature review. Journal of surgical and clinical research 5(1):47–55
- Boyd KL, Sheldon SH (2014) Principles and practice of pediatric sleep medicine. Chapter 34—childhood sleep-disorder breathing: a dental perspective. Elsevier Health Sciences
- Messner AH, Lalakea ML, Aby J, Macmahon J, Bair E (2000) Ankyloglossia: incidence and associated feeding difficulties. Archives of Otolaryngology-Head & Neck Surgery 126(1): 36-39
- Marchesan IQ (2005) Lingual frenulum: quantitative evaluation proposal. International Journal of Orofacial Myology 31: 39–48
- Marchesan IQ (2012) Lingual frenulum protocol. Int J Orofacial Myology 38:89–103
- Kotlow LA (1999) Ankyloglossia (tongue-tie): a diagnostic and treatment quandary. Quintessence International 30 (4)
- Hazelbaker AK (1993) The assessment tool for lingual frenulum function (ATLFF): use in a lactation consultant private practice
- Martinelli RLC, Marchesan IQ, Berretin-Felix G (2013) Lingual frenulum evaluation protocol for infants: relationship between anatomic and functional aspects. Rev CEFAC 15(3):599–610
- Harris PA, Taylor R, Thielke R, Payne J, Gonzalez N, Conde JG (2009) Research electronic data capture (REDCap)—a metadatadriven methodology and workflow process for providing translational research informatics support. J Biomed Inform 42(2):377– 381
- Showfety KJ, Vig PS, Matteson S (1983) A simple method for taking natural-head-position cephalograms. Am J Orthod 83(6): 495–500
- Moeller JL, Paskay LC, Gelb ML (2014) Myofunctional therapy: a novel treatment of pediatric sleep-disordered breathing. Sleep Medicine Clinics 9(2):235–243
- Ruffoli R, Giambelluca MA, Scavuzzo MC, Bonfigli D, Cristofani R, Gabriele M, Giuca MR, Giannessi F (2005) Ankyloglossia: a morphofunctional investigation in children. Oral Dis 11(3):170– 174
- Vaz AC, Bai PM (2015) Lingual frenulum and malocclusion: an overlooked tissue or a minor issue. Indian J Dent Res 26(5): 488
- Ferreira CLP, Machado BCZ, Borges CGP, Da Silva MAMR, Sforza C, De Felício CM (2014) Impaired orofacial motor functions on chronic temporomandibular disorders. J Electromyogr Kinesiol 24(4):565–571
- Guilleminault C, Huseni S, Lo L (2016) A frequent phenotype for paediatric sleep apnoea: short lingual frenulum. ERJ Open Research 2(3). doi:10.1183/23120541.00043-2016



- Defabianis P (1999) Ankyloglossia and its influence on maxillary and mandibular development.(a seven year follow-up case report). The Functional orthodontist 17(4):25–33
- Amir LH, James JP, Donath SM (2006) Reliability of the hazelbaker assessment tool for lingual frenulum function. Int Breastfeed J 1(1):1
- Ballard JL, Auer CE, Khoury JC (2002) Ankyloglossia: assessment, incidence, and effect of frenuloplasty on the breastfeeding dyad. Pediatrics 110(5):e63–e63
- Power RF, Murphy JF (2014) Tongue-tie and frenotomy in infants with breastfeeding difficulties: achieving a balance. Archives of disease in childhood:archdischild-2014-306211
- Queiroz MI (2004) Lingual frenulum: classification and speech interference. The International journal of orofacial myology: official publication of the International Association of Orofacial Myology 30:31–38
- Müller L, van Waes H, Langerweger C, Molinari L, Saurenmann RK (2013) Maximal mouth opening capacity: percentiles for healthy children 4–17 years of age. Pediatr Rheumatol 11(1):1

 Ferrés-Amat E, Pastor-Vera T, Ferrés-Amat E, Mareque-Bueno J, Prats-Armengol J, Ferrés-Padró E (2016) Multidisciplinary management of ankyloglossia in childhood. Treatment of 101 cases. A protocol. Medicina oral, patologia oral y cirugia bucal 21(1):e39

Comments

Otolaryngologists and pediatricians pay close attention to the frenulum status of newborns to enable breastfeeding. Dentists can evaluate for functional tongue tie and contribute to proper growth and development of the maxilla. This article gives us an easy way to make a judgment, but it mostly will help the dentist pay attention.

Steve Carstensen Washington, USA

